Introducing the right coronary artery

Example angiograms of the three main views

Left anterior oblique (LAO) 40°



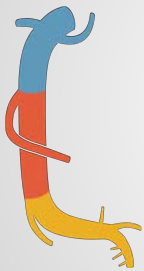

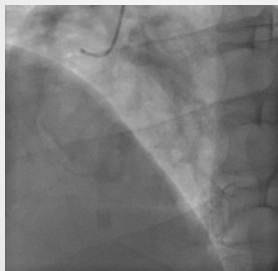

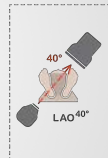

Left anterior oblique (LAO) 40°



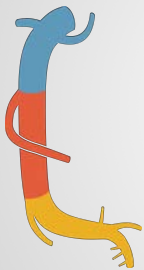

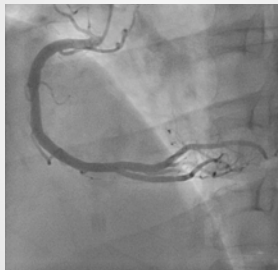

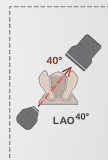

Left anterior oblique (LAO) 40°,
cranial 25°



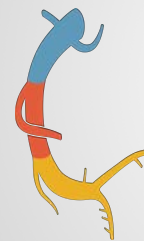

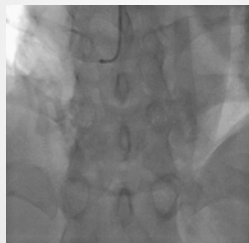

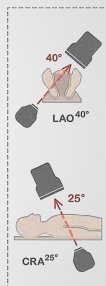

**Left anterior oblique (LAO) 40°,
cranial 25°**



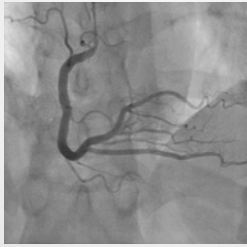

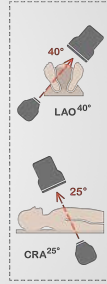

Right anterior oblique (RAO) 30°



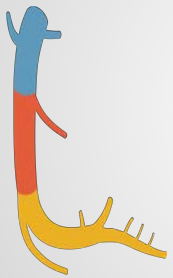

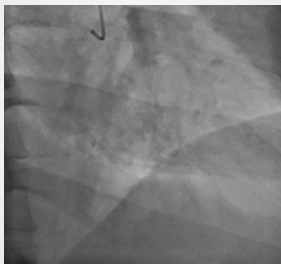

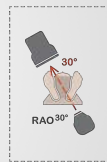

Right anterior oblique (RAO) 30°

